



Palliation in Gallbladder Cancer: The Role of Gastrointestinal Endoscopy

Tommaso Schepis¹, Ivo Boškoski^{1,2,*}, Andrea Tringali^{1,2}, Vincenzo Bove^{1,2} and Guido Costamagna^{1,2}

- ¹ Digestive Endoscopy Unit, Fondazione Policlinico Universitario Agostino Gemelli IRCCS, Largo A. Gemelli, 00168 Rome, Italy; tommaso.schepis@gmail.com (T.S.); andrea.tringali@unicatt.it (A.T.); vincenzo.bove@policlinicogemelli.it (V.B.); guido.costamagna@unicatt.it (G.C.)
- ² Centre for Endoscopic Research, Therapeutics and Training (CERTT), Università Cattolica del Sacro Cuore di Roma, Largo F. Vito, 00168 Rome, Italy
- * Correspondence: ivo.boskoski@policlinicogemelli.it

Simple Summary: Gallbladder cancer is burdened by poor prognosis, and palliation often represents the best option. Endoscopy plays a crucial role in the management of cholangitis, jaundice, gastric outlet obstruction, and pain. The aim of this study is to perform a review of the literature to assess the role of endoscopy in the palliative therapy of advanced gallbladder malignancy.

Abstract: Gallbladder cancer is a rare malignancy burdened by poor prognosis with an estimated 5-year survival of 5% to 13% due to late presentation, early infiltration of surrounding tissues, and lack of successful treatments. The only curative approach is surgery; however, more than 50% of cases are unresectable at the time of diagnosis. Endoscopy represents, together with surgery and chemotherapy, an available palliative option in advanced gallbladder cancers not eligible for curative treatments. Cholangitis, jaundice, gastric outlet obstruction, and pain are common complications of advanced gallbladder cancer that may need endoscopic management in order to improve the overall survival and the patients' quality of life. Endoscopic biliary drainage is frequently performed to manage cholangitis and jaundice. ERCP is generally the preferred technique allowing the placement of a plastic stent or a self-expandable metal stent depending on the singular clinical case. EUS-guided biliary drainage is an available alternative for patients not amenable to ERCP drainage (e.g., altered anatomy). Gastric outlet obstruction is another rare complication of gallbladder malignancy growing in contact with the duodenal wall and causing its compression. Endoscopy is a less invasive alternative to surgery, offering different options such as an intraluminal self-expandable metal stent or EUS-guided gastroenteroanastomosis. Abdominal pain associated with cancer progression is generally managed with medical treatments; however, for incoercible pain, EUS-guided celiac plexus neurolysis has been described as an effective and safe treatment. Locoregional treatments, such as radiofrequency ablation (RFA), photodynamic therapy (PDT), and intraluminal brachytherapy (IBT), have been described in the control of disease progression; however, their role in daily clinical practice has not been established yet. The aim of this study is to perform a review of the literature in order to assess the role of endoscopy and the available techniques in the palliative therapy of advanced gallbladder malignancy.

Keywords: gallbladder cancer; endoscopy; endoscopic palliation

1. Introduction

Gallbladder cancer (GBC) is a rare malignancy accounting for 1.2% of all cancers worldwide and representing 50% of biliary tract malignancies [1]. The incidence of GBC varies depending on the geographic regions, with higher incidence reported in South America and Asia [2]. Female sex, age > 60 years, obesity, family history, gallstones (particularly those with size > 3 cm), porcelain gallbladder, gallbladder polyps, anomalous



Citation: Schepis, T.; Boškoski, I.; Tringali, A.; Bove, V.; Costamagna, G. Palliation in Gallbladder Cancer: The Role of Gastrointestinal Endoscopy. *Cancers* 2022, *14*, 1686. https:// doi.org/10.3390/cancers14071686

Academic Editors: Philip De Reuver and Chella van der Post

Received: 7 February 2022 Accepted: 24 March 2022 Published: 26 March 2022

Publisher's Note: MDPI stays neutral with regard to jurisdictional claims in published maps and institutional affiliations.



Copyright: © 2022 by the authors. Licensee MDPI, Basel, Switzerland. This article is an open access article distributed under the terms and conditions of the Creative Commons Attribution (CC BY) license (https:// creativecommons.org/licenses/by/ 4.0/). pancreaticobiliary junction, chronic biliary tract infection (e.g., Salmonella Typhi), primary sclerosing cholangitis, and smoking are considered risk factors for GBC [3]. The majority of GBC derives from the epithelial surface (98%), with adenocarcinoma representing the most common histotype (76%–90% of cases), followed by papillary, squamous, and adeno-squamous lesions [4]. Rarely, GBC can arise from non-epithelial tissues with the occurrence of lymphomas, sarcomas, and neuroendocrine tumors [5]. Depending on the regional and distant spreading, GBC can be classified in stage I (when the tumor is confined only in the gallbladder -T1 N0 M0-), stage II (when the tumor has extended to the perimuscular connective tissue -T2 N0 M0-), stage IIIA (when the tumor has spread beyond the gallbladder but not contacting arteries or veins -T3 N0 M0-), stage IIIB (when a tumor of any size has spread to lymph nodes -T1,2,3 N1 M0-), stage IVA (when the tumor has invaded the main portal vein or hepatic artery and/or lymph nodes -T4 N1 M0-), and stage IVB (tumor of any size with distant metastasis or distant lymph nodes involvement -any T N2 or M1-) [6]. The only curative approach for GBC is surgery. It requires a simple cholecystectomy in the early stages or a major hepatectomy and lymphadenectomy in more advanced stages [7]. However, more than 50% of cases are unresectable at the time of diagnosis, and indeed, GBC is burdened by poor prognosis with an estimated 5-year survival of 5% to 13% due to late presentation, early infiltration of surrounding tissues, and lack of successful treatments [8]. The lack of muscularis mucosae and submucosa and the direct venous drainage from the gallbladder to the liver facilitate the spread of GBC to adjacent structures [6]. Moreover, the dissemination can also occur via intraductal spread through the hematogenous, lymphatic, neural, and peritoneal routes [9].

GBC is generally asymptomatic at early stages, and it is frequently diagnosed accidentally after cholecystectomy for lithiasic or inflammatory diseases or during abdominal imaging performed for other reasons [3]. When present, symptoms are non-specific, ranging from dyspepsia to abdominal pain. Laboratory tests may show abnormal liver function, cholestasis, and increased oncomarkers (e.g., CA19-9 and CEA) [10]. In advanced GBC, the involvement of adjacent structures can lead to severe symptoms, significantly reducing the patient's quality of life. The involvement of the main biliary duct can determine the occurrence of jaundice and cholangitis [11]. Moreover, the close anatomical connection of the gallbladder with the gastrointestinal tube can lead to gastric or intestinal obstruction [12]. Finally, the pathological involvement of neurological structures such as the celiac plexus can be responsible for severe abdominal pain requiring medical or surgical management [13].

Endoscopy, together with surgery and chemotherapy, represents an available palliative option in advanced GBC not eligible for curative treatments. The aim of this paper is to perform a review of the literature to assess the role of the endoscopic palliative management of advanced GBC presenting with locoregional complications (e.g., jaundice, cholangitis, gastric outlet obstruction, or incoercible pain) and the role of endoscopic locoregional therapy to control cancer progression.

2. Jaundice and Cholangitis

A total of 33% to 56% of patients with GBC present jaundice at the diagnosis [14]. Jaundice represents a poor prognostic factor and is frequently associated with an advanced GBC not suitable for curative treatments [15]. Jaundice in GBC can be determined by cancer intraductal spreading, direct infiltration of the common bile duct or the hilum, compression from lymph nodal metastasis, incidental biliary stone, or extensive liver metastasis [16,17]. More rarely, the patient can develop cholangitis, a life-threatening condition determined by an infectious process within the biliary tree [18]. Cholangitis, incoercible pruritus, jaundice with abdominal pain, and deep jaundice are considered indications for biliary drainage in order to reduce the risk for recurrent cholangitis, improve symptoms (e.g., pruritus and anorexia) and the quality of life [19].

Endoscopic biliary drainage (EBD), percutaneous transhepatic biliary drainage (PTBD), and surgical bypass are the available alternatives for jaundice palliation [20]. Surgical bypass is more invasive and is generally not preferred. EBD and PTBD are considered

the first option; however, the choice between the endoscopic and the percutaneous approach is not standardized and frequently depends on local facilities. In palliative biliary drainage, EBD is generally preferred rather than PTBD, which is associated with several complications, including stent occlusion, complete dislodgement, cholangitis, peri-catheter leakage, bleeding, local infection, and patients' discomfort [20]. Therefore, EBD has been reported to be associated with a lower adverse events rate and shorter hospitalization [21]. Hameed et al., in a meta-analysis of 15 studies, showed that patients undergoing PTBD presented a higher incidence of liver failure and a shorter 1-year and 5-year survival when compared with EBD [22]. Mahjoub et al. in a metanalysis involving 433 patients, reported that post-operative morbidity and mortality were higher in the PTBD group when compared with EBD (respectively 26% vs. 21% and 7.5% vs. 3.8%), although a lower incidence of procedure-related complications in the PTBD group [23].

2.1. ERCP-Guided Biliary Drainage

ERCP is the cornerstone of EBD, offering three different options to perform the biliary drainage: the placement of endoscopic naso-biliary drainage (ENBD), a plastic stent (PS), or a self-expandable metal stent (SEMS).

ENBD provides the insertion of a 5Fr-7Fr drainage tube inside the biliary tree and its exteriorization through the nose to allow external drainage [24]. Lin et al. in a metanalysis involving 925 patients, reported a lower rate of cholangitis, pancreatic fistula, and stent dysfunction in patients undergoing ENBD when compared with stent placement [25]. ENBD can be considered an option in pre-operative biliary drainage as a bridge to surgery. However, ENBD is inadequate for palliation considering the patient's discomfort e the risk for tube displacement [26].

PS and SEMS can be inserted into the biliary tract to obtain internal drainage. Major advantages of PS are the removability, the moldability (the caliber and the length of PS can be adapted to the singular biliary tree shape) (Figure 1), and the inexpensiveness [27]. On the other side, PS are burdened by the risk of stent migration (occurring in 5%–10% of cases) and stent occlusion (occurring in 30% of cases because of bacterial biofilm formation, biliary sludge, biliary reflux of dietary fibers, and clots formation) [28]. Given the risk for stent occlusion, PS exchange is generally needed every 3–6 months [29].

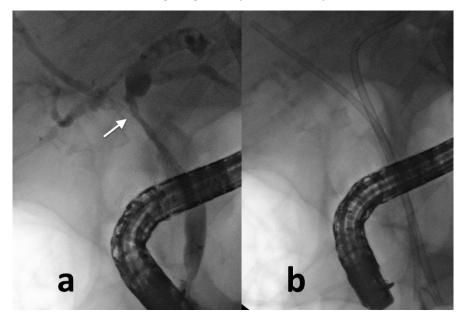

Figure 1. Gallbladder cancer invading the main hepatic confluence (arrow) (**a**); two plastic stents (**b**) are inserted to drain the bile ducts and to obtain jaundice relief.

SEMS are considered the gold standard for the EBD with palliative purpose. Therefore, SEMS are associated with a lower risk of short-term and long-term stent occlusion, lower incidence

of therapeutic failure, lower cholangitis rate, fewer need for reinterventions, and longer overall survival when compared with PS [30,31]. The fully covered SEMS (FC-SEMS), the partially covered SEMS (PC-SEMS), and the uncovered-SEMS (U-SEMS) are the three available options.

The U-SEMS presents a metallic mesh that enables the complete drainage of the side biliary branches [32]. The ingrowth of the tumor inside the stent through the metallic mesh determines a close adhesion between the biliary three and the U-SEMS, thus reducing the risk for stent migration but impeding the eventual stent removal [33]. Therefore, U-SEMS are frequently used for palliative purposes when the stent is left in place indefinitely (Figure 2). Conversely, FC-SEMS presents a plastic polymer around the metallic mesh reducing the risk for tissue ingrowth and allowing an easier removal but increasing the risk for stent migration and septic complications (the plastic covering impairs the drainage of side biliary branches) [34]. PC-SEMS presents uncovered proximal and distal ends and a plastic polymer in the central portion reducing the risk for stent migration and maintaining the possibility of stent removal [35]. FC-SEMS and PC-SEMS can be used for strictures not involving the hilum and when the EBD is required before the curative surgery or when the diagnostic algorithm has not been completed yet. U-SEMS should be preferred for palliative drainage, especially when multiple stents are needed avoiding, therefore, the obstruction of side branches [32,36].

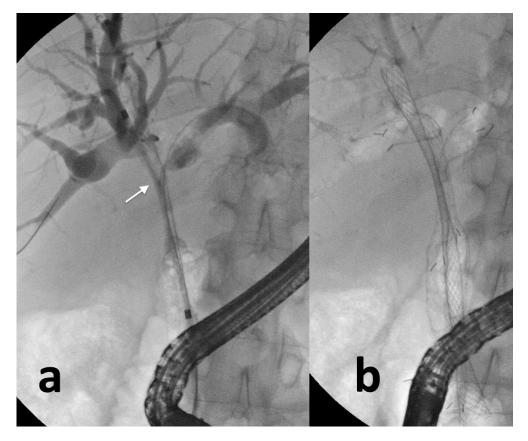

Figure 2. Complex hilar biliary stricture (arrow) in a patient with gallbladder cancer (**a**); three self-expandable metal stents are inserted (**b**) to obtain definitive palliation.

In the case of complex hilar biliary strictures, the placement of multiple SEMS may be needed to obtain complete biliary drainage. The stent-in-stent (SIS) and side-by-side (SBS) techniques are the two available options for the placement of bilateral SEMS [33]. The SIS method implies the insertion of the first SEMS over a guidewire in one emibiliary system, and subsequently the insertion of the second SEMS into the other emibiliary system via the central open mesh of the first SEMS [36]. The SBS method provides the parallel insertion of two SEMS in the two emibiliary systems [33]. The SBS method is generally preferred

over the SIS for the easier deployment technique, and the easier reintervention in case of SEMS misfunction [36]. The studies comparing the two techniques are sparse, and there is no evidence demonstrating the superiority of one of the two techniques.

Dao-jian et al. performed a retrospective study comparing metal versus plastic stents for unresectable gallbladder cancer with hilar biliary obstruction in 59 patients. They reported no differences between the two groups in terms of clinical success, the occurrence of early adverse events, and later cholangitis. However, stent patency was longer in the metal stent group (119 vs. 93 days) [37]. Similarly, Tsuyoshi et al. performed a randomized control trial to compare SEMS vs. PS in 60 patients with malignant biliary stricture (in 13 patients, the etiology was gallbladder cancer) [38]. The reported 6-month patency rate was significantly higher in SEMS (81% vs. 20%), the 50% patency period was 359 days in the SEMS group, and 112 days in the PS group, the mean number of reinterventions was higher in PS groups, and the overall total costs were lower in SEMS group.

2.2. EUS-Guided Biliary Drainage

When the transpapillary biliary drainage is technically difficult (e.g., in gastric outlet obstruction, in tight biliary stricture, or in altered anatomy), the EUS-guided biliary drainage (EUS-BD) can represent a valid alternative to EBD [39]. With EUS, the biliary tract can be accessed from the intrahepatic or the extrahepatic route. The intrahepatic approach involves the transgastric puncture of the left hepatic system and the consequent insertion of a guidewire throughout the papilla [40]. The extrahepatic approach provides the direct puncture of the dilated common bile duct (Figure 3) [41]. Once the biliary tree has been accessed, the biliary drainage can be performed: (1) transmurally by placement of a stent in order to create a direct communication between the biliary tree and the digestive tube (the available techniques are the choledochoduodenostomy, choledochogastrostomy, hepaticoduodenostomy, and hepaticogastrostomy); (2) anterogradely by the passage of a guidewire through the stenosis until the papilla and the releasing of a stent; (3) retrogradely (rendez-vous technique) by the insertion of a guidewire until the papilla, exchange of the endoscopice with a duodenoscope and placement of a stent via the papilla using the guidewire as a route [42].

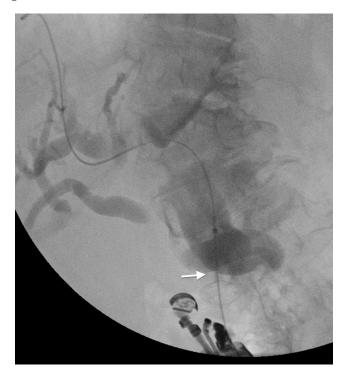

Figure 3. EUS-guided choledoco-duodenostomy with a lumen-apposing metal stent (arrow) to drain the bile duct in a patient with gallbladder cancer.

Jin et al. performed a metanalysis including 302 patients with distant malignant biliary obstruction treated with EUS- or ERCP-guided biliary drainage [43]. They reported no differences in terms of technical success rate, clinical success rate, and total adverse events between the two procedures. EUS-BD presented a lower incidence of post-procedural pancreatitis, stent dysfunction, and tumor ingrowth. In another metanalysis, Han et al. included 756 patients and reported no significant differences between EUS-BD and ERCP in terms of success rate and safety [44].

3. Gastric Outlet Obstruction (GOO)

Patients with advanced GBC can present mechanical gastric outlet obstruction (GOO) due to duodenal compression or infiltration [45]. The clinical presentation of GOO includes early satiety, postprandial epigastric tenderness, nausea, vomiting, anorexia, weight loss, epigastric pain, and dyselectroliteemia [46]. Most patients with GOO have a short life expectancy if left untreated and present a significant reduction in the quality of life [47]. Traditionally surgery was considered the standard palliative treatment for patients with GOO [48]. The surgical technique provides an open or laparoscopic gastrojejunostomy. Although this technique is associated with suitable clinical outcomes allowing symptoms relief in a high percentage of patients, it is an invasive procedure burdened by operative and peri-operative complications in such fragile patients [49]. Endoscopy represents a less invasive alternative to manage the GOO.

3.1. Endoscopic Self-Expandable Metal Stent

As described for biliary strictures, also for gastro-duodenal stenting, there are three different options: U-SEMS, PC-SEMS, and FC-SEMS [50]. PC-SEMS and FC-SEMS present a silicon or plastic membrane covering the metallic mesh that reduces the risk for tumor ingrowth but increases the risk for stent migration [51]. Tringali et al. performed a metanalysis of 9 studies, including 1741 patients with GOO treated with endoscopic placement of U-SEMS or FC-SEMS [52]. They reported a higher risk for stent occlusion in U-SEMS and a higher risk for migration in FC-SEMS. No differences were found in terms of success rate, overall adverse events, reintervention rate, dysfunction rate, and patient survival. Generally, in patients with poor prognosis and with duodenal stenosis near the major papilla, U-SEMS are considered the first option (Figure 4) [51]. Covered stents are preferred in benign strictures to allow the eventual stent removal [53]. The correct position of the SEMS across the stricture is critical in order to increase clinical success and reduce the occurrence of adverse events [54]. Various stent lengths are available for a correct adaptation to patients' characteristics. In a systematic review by Dormann et al., the reported technical and clinical success rates of endoscopic stenting were, respectively, 97% and 97.4% [55]. Similar results were reported by Halsema E. et al. in a pooled analysis of 19 prospective studies involving 1281 patients with GOO [56]. The technical and clinical success rates were 97.3% and 85.7%, respectively. Jeurnink et al., in a systematic review, compared the outcomes of endoscopic stent placement and surgical gastrojejunostomy.

No differences were found in terms of technical success (96% vs. 100%) and adverse events occurrence (early AEs 7% vs. 6% and late AEs 18% vs. 17%) [57]. Although the suitable clinical and technical success rate, endoscopic stenting is burdened by early and late AEs. Stent occlusion is the most common complication (incidence range 8%–25.4%) due to tumor ingrowth or food impaction [58]. Stent occlusion due to tumor ingrowth can be managed with the placement of a coaxial stent (stent-in-stent technique) [59]. Stent migration is less common (incidence range 0%–19.4%) and occurs more frequently in covered stents [51]. Stent fracture, cholangitis, bleeding, intestinal perforation are other described complications [51].

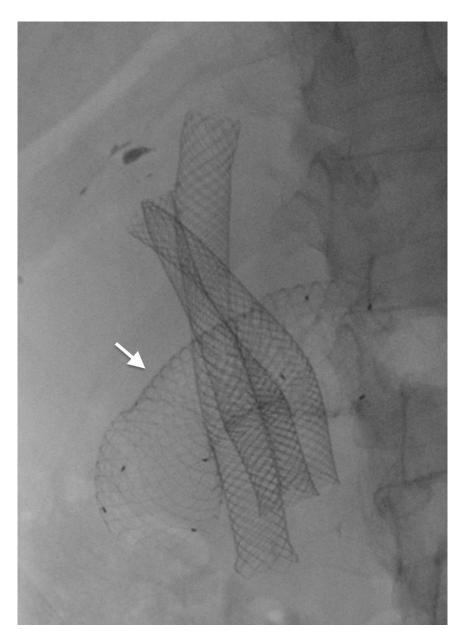

Figure 4. A duodenal uncovered metal stent (arrow) is placed to palliate a duodenal stricture secondary to invasion from gallbladder cancer. Three metal biliary stents were previously placed for jaundice palliation.

3.2. EUS-Guided Gastro-Enteral Anastomosis

Endoscopic ultrasonography-guided gastrojejunostomy (EUS-GJ) has been described as an available alternative for the management of GOO [12]. EUS-GJ implies the transgastric identification of the jejunum distal to the obstruction and subsequent creation of a gastroenteric anastomosis [60]. Technically, the anastomosis is performed with the placement of a lumen-apposing metal stent (LAMS), a bi-flagged-covered stent with uncovered ends, to reduce the risk for migration (Figure 5) [61].

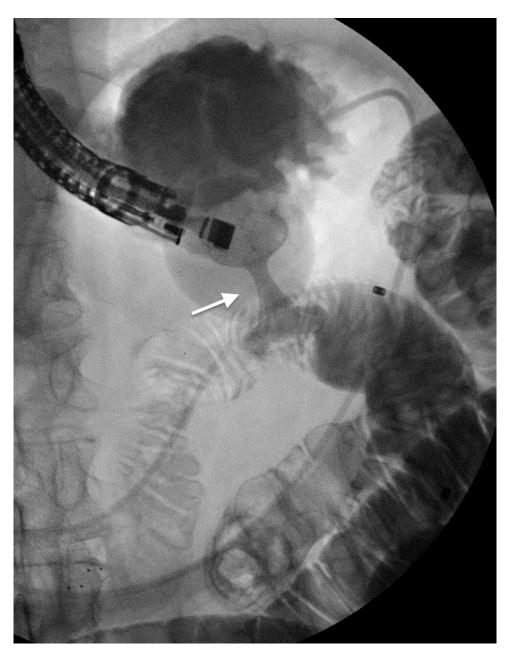

Figure 5. EUS-guided gastro-jejunostomy by lumen-apposing metal stent (arrow).

The reported technical and clinical success rates of EUS-GJ were, respectively, 92% and 90%; however, the procedure is burdened by the risk of complications such as stent dislodgement, peritonitis, bleeding, pneumoperitoneum, hemoperitoneum, abdominal pain, and leakage [62]. Similar results were reported by McCarty et al. in a metanalysis of 5 studies, including 199 patients treated with EUS-GJ [63]. They reported a technical success rate of 92.90%, a clinical success rate of 90.11%, an AEs occurrence rate of 5.61%, and a reintervention rate of 11.43%. Boghossian et al. performed a metanalysis in order to compare the clinical outcomes of EUS-GJ and ES, the technical success rate was 93% and 98%, respectively; the clinical success rate was 88% and 78%, respectively; the AEs rate was 11% and 31%, respectively; and the occurrence of stent occlusion was 3% and 24%, respectively; the clinical success rate was 86% and 90%, respectively; the AEs rate was 11% and 10%, respectively; and the length of hospital stay was longer in SGJ.

Perez-Miranda et al., in a multicentric study, compared EUS-GJ and SGJ and found no differences in terms of technical and clinical success rate between the two groups; however, SGJ was reported to have a significantly higher incidence of AEs when compared with EUS-GJ (41% vs. 12%) [65].

4. Caeliac Plexus Neurolisis

Right upper quadrant or epigastric pain is one of the most common symptoms associated with advanced GBC occurring in more than 50% of patients [66]. In this setting, the pain can be determined by the gallbladder overdistention or the malignant infiltration of the surrounding tissues [67]. As for other cancers, the medical approach to pain follows a stepwise approach from NSAIDs to strong opioids [68]. However, opioids are burdened by several complications, including constipation, nausea, vomiting, sedation, tolerance, and dependence [69]. Interventional treatments such as nerve blocks, neuromodulation, intrathecal drug delivery, and radiotherapy have been described as alternative or adjuvant therapy to classical pain drugs [70]. Fluoroscopy, ultrasound, and computed tomographyguided nerve block and neurolysis are often used to treat incoercible pain. The upper abdominal organs are innerved by the celiac plexus, located retroperitoneally around the origin of the celiac artery [71]. Celiac plexus neurolysis (CPN) implies the chemical ablation of nerve tissues to reduce the transmission of pain sensation. Formerly, CPN was performed surgically or with radiologic guidance. However, the celiac plexus is easily accessed by EUS, and consequently, an EUS-guided CPN has been developed [72]. The EUS-CPN procedure involves the EUS identification of the celiac plexus, the insertion of a needle within the plexus, and the injection of chemical substances (e.g., alcohol). Alternatively, an EUS-guided celiac plexus RFA ablation can be performed [73]. EUS-guided CPN was reported as a safe technique with minor adverse events such as hypotension and diarrhea [13].

The role of EUS-CPN has been widely evaluated in the management of pancreatic cancer-related pain, with a reported efficacy in alleviating abdominal pain in 72% of cases [74]. Wyse J.M. performed a randomized double-blinded controlled trial and randomly divided 96 patients presenting with pancreatic cancer-related pain into two groups: 48 were treated with EUS-CPN, and 48 were treated with standard medical treatments [75]. Pain relief at 1 and 3 months follow-up was greater in the EUS-CPN group, and morphine consumption was lower at 3 months follow-up in the EUS-CPN group. The role of EUS-CPN in the management of pain related to GBC has been less widely investigated. Praveer et al. published the largest case series of EUS-CPN performed in 21 patients with GBC [13]. They documented a technical success rate of 90%. Pain relief was experienced in 95% at week 2, in 63% and 61% at week 4 and week 8; there was a significant reduction in analgesics consumption at week 2 and 4.

5. Locoregional Therapies

Considering the poor prognosis and the lack of curative treatment for advanced GBC, new endoscopic locoregional treatments have been described to prolong the patient's survival and improve the quality of life. Endoscopic radiofrequency ablation (RFA), intraluminal brachytherapy (IBT), and endoscopic photodynamic therapy (PDT) have been studied for the management of biliary malignancies [76–79].

RFA involves the insertion of a bipolar electrode within the tumor tissue and the application of an alternating electric current. The production of high temperatures leads to tissue-coagulative necrosis and consequently reduction in tumor size [80]. The intrabiliary application of RFA has been described for malignant biliary stenosis [81]. Endobiliary-RFA was demonstrated to prolong the biliary stent patency and the patients' overall survival [77]. Lee et al. reported the use of endobiliary-RFA in 30 patients with malignant biliary stricture (among them, 2 were diagnosed with GBC) [82]. The overall duration of stent patency and survival were, respectively, 236 days and 383 days. Post-procedural adverse events occurred in 10% of patients (two pancreatitis and one cholangitis).

IBT provides the local delivery of high-dose radiation, enhancing the anti-neoplastic effect inside the tumor tissue and reducing the exposure to radiation of adjacent structures. The endoscopic approach involves the placement of a naso-biliary tube (NBT) in the biliary tree, and the insertion of a BT catheter inside the NBT for the delivery of high-dose radiation or the placement of a ¹²⁴I seeds stent through the biliary stricture [78,83]. Xu et al., in a metanalysis of 12 studies involving 641 patients with malignant biliary obstruction (among them 45 were diagnosed with GBC), reported that patients treated with IBT were associated with lower incidence of stent occlusion and longer overall survival when compared with patients treated with biliary stent alone [84]. No differences in terms of complications were reported.

PDT involves the intravenous injection of a photosensitizer followed by irradiation with a specific wavelength of light in order to produce a selective ablation of cancer cells and a modulation of the cancer microenvironment [85]. Several studies analyzed the role of PTD in biliary malignancy, particularly in cholangiocarcinoma [86]. Leggett et al., in a meta-analysis of six studies, demonstrated that the association of biliary stenting with PDT was associated with improved biliary drainage, better quality of life, and longer survival [87]. However, the role of PDT in advanced GBC has not been evaluated yet, and more studies are needed to assess its safety and efficacy.

6. Conclusions

The overall prognosis of GBC is poor, with an estimated 5-year survival of 5% to 13% [8]. The only curative approach is still surgery today; however, more than 50% of patients present at the diagnosis had an advanced GBC not amenable to surgical treatments [45]. Jaundice, cholangitis, vomiting, abdominal pain may be the first clinical presentation of GBC requiring a palliative treatment. Endoscopy is rising as the goldstandard mini-invasive technique for the management of palliation in several oncological settings. In patients presenting with advanced GBC associated with cholangitis or jaundice, endoscopic biliary drainage is frequently the preferred procedure [20]. Cholangitis is a life-threatening condition and is considered an absolute indication for biliary drainage [19]. Jaundice associated with pruritus or abdominal pain is also considered an indication for biliary drainage in order to improve the quality of life and prolong the patient's overall survival and permit treatments by chemo-radiation therapy [19]. ERCP is the master technique to perform endoscopic biliary drainage [32]. With palliative purpose, the uncovered metallic stents (U-SEMS) are generally preferred as their longer patency and lower risk for stent migration. A complete endoscopic biliary drainage (>50% of liver volume) should always be performed in order to reduce the risk for supra-infection and liver failure [32]. When ERCP is not feasible (e.g., for altered anatomy or failed cannulation for tight stricture), the EUS-BD can be considered a valid alternative [39]. The choice among the several EUS procedures available (e.g., choledochoduodenostomy, choledochogastrostomy, hepaticoduodenostomy, and hepaticogastrostomy) depend on local facilities and should be carefully evaluated in each singular patient [42]. GOO is another possible complication of advanced GBC associated with a strong reduction in patients' quality of life [46]. Endoscopy offers a mini-invasive alternative to surgical gastrojejunostomy [52]. The endoscopic approach includes the placement of an endoluminal SEMS or the performance of a EUS-GJ. Endoluminal SEMS are the most used in the daily clinical practice; however, the interest on EUS-GJ is rising as this procedure appears to be safe and effective [62]. EUS offers also the opportunity to manage incoercible pain in patients with advanced GBC. Therefore, EUS-guided celiac plexus neurolysis seems to be an effective and safe procedure [72]. However, its role has been widely investigated mainly for pancreatic cancer and few data are available on advanced GBC. Finally, the role of locoregional treatments such as RFA, IBT, and PDT has been described in GBC [76–78]. However, their efficacy has not been deeply investigated yet and more studied are needed to use these procedures in daily practice.

In conclusion, endoscopic palliation in advanced GBC plays a crucial role in the improvement of patients' quality of life and the prolongation of overall survival. Each patient should be carefully examined in order to choose the endoscopic technique that better fits with the specific clinical case. The different endoscopic techniques, surgery, and interventional radiology should be combined in order to obtain the best clinical outcomes.

Author Contributions: T.S. and I.B. conceived the present study. T.S., I.B., A.T. and V.B. drafted the manuscript. G.C. and I.B. critically revised the paper. All authors have read and agreed to the published version of the manuscript.

Funding: This research received no external funding.

Conflicts of Interest: Ivo Boskoski is a consultant for Apollo Endosurgery, Cook Medical, Boston Scientific, and Nitinotes. Guido Costamanga is a consultant for Cook Medical, Boston Scientific, and Olympus. All the other authors have nothing to declare.

References

- 1. Bray, F.; Ferlay, J.; Soerjomataram, I.; Siegel, R.L.; Torre, L.A.; Jemal, A. Global cancer statistics 2018: GLOBOCAN estimates of incidence and mortality worldwide for 36 cancers in 185 countries. *CA Cancer J. Clin.* **2018**, *68*, 394–424. [CrossRef]
- Carriaga, M.T.; Henson, D.E. Liver, gallbladder, extrahepatic bile ducts, and pancreas. *Cancer* 1995, 75 (Suppl. S1), 171–190. [CrossRef]
- Ganeshan, D.; Kambadakone, A.; Nikolaidis, P.; Subbiah, V.; Subbiah, I.M.; Devine, C. Current update on gallbladder carcinoma. *Abdom. Radiol.* 2021, 46, 2474–2489. [CrossRef] [PubMed]
- 4. Henson, D.E.; Albores-Saavedra, J.; Corle, D. Carcinoma of the gallbladder. Histologic types, stage of disease, grade, and survival rates. *Cancer* **1992**, *70*, 1493–1497. [CrossRef]
- Samuel, S.; Mukherjee, S.; Ammannagari, N.; Pokuri, V.K.; Kuvshinoff, B.; Groman, A.; LeVea, C.M.; Iyer, R. Clinicopathological characteristics and outcomes of rare histologic subtypes of gallbladder cancer over two decades: A population-based study. *PLoS* ONE 2018, 13, e0198809. [CrossRef]
- 6. Furlan, A.; Ferris, J.V.; Hosseinzadeh, K.; Borhani, A.A. Gallbladder carcinoma update: Multimodality imaging evaluation, staging, and treatment options. *AJR Am. J. Roentgenol.* **2008**, *191*, 1440–1447. [CrossRef] [PubMed]
- Giannis, D.; Cerullo, M.; Moris, D.; Shah, K.N.; Herbert, G.; Zani, S.; Blazer, D.G.; Allen, P.J.; Lidsky, M.E. Validation of the 8th Edition American Joint Commission on Cancer (AJCC) Gallbladder Cancer Staging System: Prognostic Discrimination and Identification of Key Predictive Factors. *Cancers* 2021, 13, 547. [CrossRef]
- Mekeel, K.L.; Hemming, A.W. Surgical management of gallbladder carcinoma: A review. J. Gastrointest. Surg. 2007, 11, 1188–1193. [CrossRef] [PubMed]
- 9. Reid, K.M.; Ramos-De la Medina, A.; Donohue, J.H. Diagnosis and surgical management of gallbladder cancer: A review. J. Gastrointest. Surg. 2007, 11, 671–681. [CrossRef]
- 10. Wang, Y.F.; Feng, F.L.; Zhao, X.H.; Ye, Z.X.; Zeng, H.P.; Li, Z.; Jiang, X.Q.; Peng, Z.H. Combined detection tumor markers for diagnosis and prognosis of gallbladder cancer. *World J. Gastroenterol.* **2014**, *20*, 4085–4092. [CrossRef]
- Singh, A.; Gelrud, A.; Agarwal, B. Biliary strictures: Diagnostic considerations and approach. *Gastroenterol. Rep.* 2015, *3*, 22–31. [CrossRef] [PubMed]
- 12. Tsuchiya, T.; Sofuni, A.; Itoi, T. Case of successful endoscopic ultrasonography-guided gastrojejunostomy for gastric outlet obstruction caused by gallbladder carcinoma. *Dig. Endosc.* **2019**, *31* (Suppl. S1), 66–67. [CrossRef] [PubMed]
- 13. Rai, P.; Cr, L.; Kc, H. Endoscopic ultrasound-guided celiac plexus neurolysis improves pain in gallbladder cancer. *Indian J. Gastroenterol.* **2020**, *39*, 171–175. [CrossRef]
- 14. Bertran, E.; Heise, K.; Andia, M.E.; Ferreccio, C. Gallbladder cancer: Incidence and survival in a high-risk area of Chile. *Int. J. Cancer.* **2010**, *127*, 2446–2454. [CrossRef] [PubMed]
- 15. Oertli, D.; Herzog, U.; Tondelli, P. Primary carcinoma of the gallbladder: Operative experience during a 16 year period. *Eur. J. Surg.* **1993**, *159*, 415–420. [PubMed]
- 16. Hawkins, W.G.; DeMatteo, R.P.; Jarnagin, W.R.; Ben-Porat, L.; Blumgart, L.H.; Fong, Y. Jaundice predicts advanced disease and early mortality in patients with gallbladder cancer. *Ann. Surg. Oncol.* **2004**, *11*, 310–315. [CrossRef] [PubMed]
- Tran, T.B.; Norton, J.A.; Ethun, C.G.; Pawlik, T.M.; Buettner, S.; Schmidt, C.; Beal, E.W.; Hawkins, W.G.; Fields, R.C.; Krasnick, B.A.; et al. Gallbladder Cancer Presenting with Jaundice: Uniformly Fatal or Still Potentially Curable? *J. Gastrointest. Surg.* 2017, 21, 1245–1253. [CrossRef]
- 18. Mohammad Alizadeh, A.H. Cholangitis: Diagnosis, Treatment and Prognosis. J. Clin. Transl. Hepatol. 2017, 5, 404–413. [CrossRef]
- 19. Jha, A.K.; Jha, P.; Jha, S.K.; Keshari, R. Plastic versus metal stents for inoperable gallbladder cancer with hilar biliary obstruction: The jury is still out. *Ann. Gastroenterol.* **2021**, *34*, 12–19.
- Subramani, V.N.; Avudaiappan, M.; Yadav, T.D.; Kumar, H.; Sharma, V.; Mandavdhare, H.; Gorsi, U.; Singh, H. Outcome Following Percutaneous Transhepatic Biliary Drainage (PTBD) in Carcinoma Gallbladder: A Prospective Observational Study. J. Gastrointest. Cancer. 2021. [CrossRef] [PubMed]

- 21. Inamdar, S.; Slattery, E.; Bhalla, R.; Sejpal, D.V.; Trindade, A.J. Comparison of Adverse Events for Endoscopic vs Percutaneous Biliary Drainage in the Treatment of Malignant Biliary Tract Obstruction in an Inpatient National Cohort. *JAMA Oncol.* 2016, 2, 112–117. [CrossRef] [PubMed]
- Hameed, A.; Pang, T.; Chiou, J.; Pleass, H.; Lam, V.; Hollands, M.; Johnston, E.; Richardson, A.; Yuen, L. Percutaneous vs. endoscopic pre-operative biliary drainage in hilar cholangiocarcinoma—A systematic review and meta-analysis. *HPB* 2016, *18*, 400–410. [CrossRef] [PubMed]
- Al Mahjoub, A.; Menahem, B.; Fohlen, A.; Dupont, B.; Alves, A.; Launoy, G.; Lubrano, J. Preoperative Biliary Drainage in Patients with Resectable Perihilar Cholangiocarcinoma: Is Percutaneous Transhepatic Biliary Drainage Safer and More Effective than Endoscopic Biliary Drainage? A Meta-Analysis. J. Vasc. Interv. Radiol. 2017, 28, 576–582. [CrossRef] [PubMed]
- Itoi, T.; Tsuyuguchi, T.; Takada, T.; Strasberg, S.M.; Pitt, H.A.; Kim, M.H.; Belli, G.; Mayumi, T.; Yoshida, M.; Miura, F.; et al. TG13 indications and techniques for biliary drainage in acute cholangitis (with videos). *J. Hepatobiliary Pancreat. Sci.* 2013, 20, 71–80. [CrossRef]
- Lin, H.; Li, S.; Liu, X. The safety and efficacy of nasobiliary drainage versus biliary stenting in malignant biliary obstruction: A systematic review and meta-analysis. *Medicine* 2016, 95, e5253. [CrossRef]
- Kawashima, H.; Itoh, A.; Ohno, E.; Itoh, Y.; Ebata, T.; Nagino, M.; Goto, H.; Hirooka, Y. Preoperative endoscopic nasobiliary drainage in 164 consecutive patients with suspected perihilar cholangiocarcinoma: A retrospective study of efficacy and risk factors related to complications. *Ann. Surg.* 2013, 257, 121–127. [CrossRef]
- 27. ASGE Technology Assessment Committee; Pfau, P.R.; Pleskow, D.K.; Banerjee, S.; Barth, B.A.; Bhat, Y.M.; Desilets, D.J.; Gottlieb, K.T.; Maple, J.T.; Siddiqui, U.D.; et al. Pancreatic and biliary stents. *Gastrointest Endosc.* **2013**, 77, 319–327. [CrossRef] [PubMed]
- Kwon, C.I.; Lehman, G.A. Mechanisms of Biliary Plastic Stent Occlusion and Efforts at Prevention. *Clin Endosc.* 2016, 49, 139–146. [CrossRef] [PubMed]
- Schmassmann, A.; Von Gunten, E.; Knuchel, J.; Scheurer, U.; Fehr, H.F.; Halter, F. Wallstents versus plastic stents in malignant biliary obstruction: Effects of stent patency of the first and second stent on patient compliance and survival. *Am. J. Gastroenterol.* 1996, 91, 654–659.
- 30. Sawas, T.; Al Halabi, S.; Parsi, M.A.; Vargo, J.J. Self-expandable metal stents versus plastic stents for malignant biliary obstruction: A meta-analysis. *Gastrointest. Endosc.* **2015**, *82*, 256–267.e7. [CrossRef]
- Hong, W.D.; Chen, X.W.; Wu, W.Z.; Zhu, Q.H.; Chen, X.R. Metal versus plastic stents for malignant biliary obstruction: An update meta-analysis. *Clin. Res. Hepatol. Gastroenterol.* 2013, 37, 496–500. [CrossRef]
- 32. Costamagna, G.; Tringali, A. Can we insert a covered stent, partially or not, in case of hilar biliary stenosis? *Endosc. Int. Open* **2017**, *5*, E1218–E1219. [CrossRef] [PubMed]
- 33. Kitamura, K.; Yamamiya, A.; Ishii, Y.; Mitsui, Y.; Nomoto, T.; Yoshida, H. Side-by-side partially covered self-expandable metal stent placement for malignant hilar biliary obstruction. *Endosc. Int. Open* **2017**, *5*, E1211–E1217. [CrossRef] [PubMed]
- Inoue, T.; Okumura, F.; Naitoh, I.; Fukusada, S.; Kachi, K.; Ozeki, T.; Anbe, K.; Iwasaki, H.; Mizushima, T.; Kobayashi, Y.; et al. Feasibility of the placement of a novel 6-mm diameter threaded fully covered self-expandable metal stent for malignant hilar biliary obstructions (with videos). *Gastrointest. Endosc.* 2016, 84, 352–357. [CrossRef]
- 35. Jain, D.; Stein, A.; Hasan, M.K. Stepwise Algorithmic Approach to Endoscopic Removal of Biliary Partially Covered and Uncovered Self-Expanding Metal Stents. *Clin. Endosc.* **2021**, *54*, 608–612. [CrossRef]
- 36. Boškoski, I.; Schepis, T.; Tringali, A.; Familiari, P.; Bove, V.; Attili, F.; Landi, R.; Perri, V.; Costamagna, G. Personalized Endoscopy in Complex Malignant Hilar Biliary Strictures. *J. Pers. Med.* **2021**, *11*, 78. [CrossRef]
- Gao, D.J.; Hu, B.; Ye, X.; Wang, T.T.; Wu, J. Metal versus plastic stents for unresectable gallbladder cancer with hilar duct obstruction. *Dig. Endosc.* 2017, 29, 97–103. [CrossRef]
- Mukai, T.; Yasuda, I.; Nakashima, M.; Doi, S.; Iwashita, T.; Iwata, K.; Kato, T.; Tomita, E.; Moriwaki, H. Metallic stents are more efficacious than plastic stents in unresectable malignant hilar biliary strictures: A randomized controlled trial. *J. Hepatobiliary Pancreat Sci.* 2013, 20, 214–222. [CrossRef]
- Giovannini, M.; Moutardier, V.; Pesenti, C.; Bories, E.; Lelong, B.; Delpero, J.R. Endoscopic ultrasound-guided bilioduodenal anastomosis: A new technique for biliary drainage. *Endoscopy* 2001, 33, 898–900. [CrossRef]
- 40. Venkatachalapathy, S.; Nayar, M.K. Therapeutic endoscopic ultrasound. Frontline Gastroenterol. 2017, 8, 119–123. [CrossRef]
- 41. Iwashita, T.; Doi, S.; Yasuda, I. Endoscopic ultrasound-guided biliary drainage: A review. *Clin. J. Gastroenterol.* **2014**, *7*, 94–102. [CrossRef] [PubMed]
- 42. Lesmana, C.R.A.; Mandasari, B.K.D. The new era of endoscopic ultrasound in biliary disorders. *Clin. J. Gastroenterol.* 2021, 14, 923–931. [CrossRef] [PubMed]
- Jin, Z.; Wei, Y.; Lin, H.; Yang, J.; Jin, H.; Shen, S.; Zhang, X. Endoscopic ultrasound-guided versus endoscopic retrograde cholangiopancreatography-guided biliary drainage for primary treatment of distal malignant biliary obstruction: A systematic review and meta-analysis. *Dig. Endosc.* 2020, 32, 16–26. [CrossRef] [PubMed]
- Han, S.Y.; Kim, S.O.; So, H.; Shin, E.; Kim, D.U.; Park, D.H. EUS-guided biliary drainage versus ERCP for first-line palliation of malignant distal biliary obstruction: A systematic review and meta-analysis. *Sci. Rep.* 2019, *9*, 16551. [CrossRef]
- 45. Gupta, A.; Gupta, S.; Chauhan, U.; Kumar, U.; Sharma, N.; Ahuja, R.; Rajput, D.; Gupta, M. Symptom Palliation in Advanced GallBladder Cancer: An Institutional Experience. *Indian J. Palliat. Care* **2019**, *25*, 514–516. [CrossRef]

- 46. Niculescu, Z.; Ulmeanu, V.; Ghinea, M.M.; Mocanu, L.; Niculescu, C.; Grigorian, M. Gallbladder carcinoma—A rare cause of pyloric-duodenal stenosis. *Rom. J. Morphol. Embryol.* **2016**, *57*, 1165–1170.
- Del Piano, M.; Ballarè, M.; Montino, F.; Todesco, A.; Orsello, M.; Magnani, C.; Garello, E. Endoscopy or surgery for malignant GI outlet obstruction? *Gastrointest. Endosc.* 2005, 61, 421–426. [CrossRef]
- 48. Brune, I.B.; Feussner, H.; Neuhaus, H.; Classen, M.; Siewert, J.R. Laparoscopic gastrojejunostomy and endoscopic biliary stent placement for palliation of incurable gastric outlet obstruction with cholestasis. *Surg. Endosc.* **1997**, *11*, 834–837. [CrossRef]
- Maetani, I.; Tada, T.; Ukita, T.; Inoue, H.; Sakai, Y.; Nagao, J. Comparison of duodenal stent placement with surgical gastrojejunostomy for palliation in patients with duodenal obstructions caused by pancreaticobiliary malignancies. *Endoscopy* 2004, 36, 73–78.
- Yamao, K.; Kitano, M.; Chiba, Y.; Ogura, T.; Eguchi, T.; Moriyama, I.; Yamashita, Y.; Kato, H.; Kayahara, T.; Hoki, N.; et al. Endoscopic placement of covered versus uncovered self-expandable metal stents for palliation of malignant gastric outlet obstruction. *Gut* 2021, *70*, 1244–1252. [CrossRef]
- 51. Patel, A.; Sethi, A. Endoscopic management of malignant gastric outlet obstruction. *Tech. Innov. Gastrointest. Endosc.* 2020, 22, 220–224. [CrossRef]
- Tringali, A.; Costa, D.; Anderloni, A.; Carrara, S.; Repici, A.; Adler, D.G. Covered versus uncovered metal stents for malignant gastric outlet obstruction: A systematic review and meta-analysis. *Gastrointest. Endosc.* 2020, *92*, 1153–1163.e9. [CrossRef] [PubMed]
- 53. Choi, W.J.; Park, J.J.; Park, J.; Lim, E.H.; Joo, M.K.; Yun, J.W.; Noh, H.; Kim, S.H.; Choi, W.S.; Lee, B.J.; et al. Effects of the temporary placement of a self-expandable metallic stent in benign pyloric stenosis. *Gut Liver.* **2013**, *7*, 417–422. [CrossRef] [PubMed]
- 54. Sasaki, T.; Yoshio, T.; Fujisaki, J. Adjusting the length and direction of the redundant duodenal stent using a detachable snare and endoclips. *Dig. Endosc.* **2018**, *30*, 686–687. [CrossRef] [PubMed]
- Dormann, A.; Meisner, S.; Verin, N.; Wenk Lang, A. Self-expanding metal stents for gastroduodenal malignancies: Systematic review of their clinical effectiveness. *Endoscopy* 2004, *36*, 543–550. [CrossRef] [PubMed]
- 56. Van Halsema, E.E.; Rauws, E.A.J.; Fockens, P.; Van Hooft, J.E. Self-expandable metal stents for malignant gastric outlet obstruction: A pooled analysis of prospective literature. *World J. Gastroenterol.* **2015**, *21*, 12468–12481. [CrossRef] [PubMed]
- 57. Jeurnink, S.M.; van Eijck, C.H.; Steyerberg, E.W.; Kuipers, E.J.; Siersema, P.D. Stent versus gastrojejunostomy for the palliation of gastric outlet obstruction: A systematic review. *BMC Gastroenterol.* 2007, 7, 18. [CrossRef]
- van Hooft, J.E.; Uitdehaag, M.J.; Bruno, M.J.; Timmer, R.; Siersema, P.D.; Dijkgraaf, M.G.W.; Fockens, P. Efficacy and safety of the new WallFlex enteral stent in palliative treatment of malignant gastric outlet obstruction (DUOFLEX study): A prospective multicenter study. *Gastrointest. Endosc.* 2009, 69, 1059–1066. [CrossRef]
- Mo, J.W.; Kim, Y.M.; Kim, J.H.; Shin, S.Y.; Youn, Y.H.; Park, H. Clinical outcomes after multiple self-expandable metallic stent placement using stent-in-stent technique for malignant gastric outlet obstruction. *Medicine* 2020, 99, e19432. [CrossRef]
- Kim, J.; Choi, I.J.; Kim, C.G.; Lee, J.Y.; Cho, S.J.; Park, S.R.; Lee, J.H.; Ryu, K.W.; Kim, Y.W.; Park, Y.I. Self-expandable metallic stent placement for malignant obstruction in patients with locally recurrent gastric cancer. Surg. Endosc. 2011, 25, 1505–1513. [CrossRef]
- Mussetto, A.; Fugazza, A.; Fuccio, L.; Triossi, O.; Repici, A.; Anderloni, A. Current uses and outcomes of lumen-apposing metal stents. Ann. Gastroenterol. 2018, 31, 535–540. [PubMed]
- 62. Iqbal, U.; Khara, H.S.; Hu, Y.; Kumar, V.; Tufail, K.; Confer, B.; Diehl, D.L. EUS-guided gastroenterostomy for the management of gastric outlet obstruction: A systematic review and meta-analysis. *Endosc. Ultrasound.* **2020**, *9*, 16–23. [CrossRef] [PubMed]
- 63. McCarty, T.R.; Garg, R.; Thompson, C.C.; Rustagi, T. Efficacy and safety of EUS-guided gastroenterostomy for benign and malignant gastric outlet obstruction: A systematic review and meta-analysis. *Endosc. Int. Open* **2019**, *7*, E1474–E1482. [CrossRef] [PubMed]
- Boghossian, M.B.; Funari, M.P.; De Moura, D.T.H.; McCarty, T.R.; Sagae, V.M.T.; Chen, Y.I.; Mendieta, P.J.O.; Neto, F.L.P.; Bernardo, W.M.; dos Santos, M.E.L.; et al. EUS-guided gastroenterostomy versus duodenal stent placement and surgical gastrojejunostomy for the palliation of malignant gastric outlet obstruction: A systematic review and meta-analysis. *Langenbecks Arch. Surg.* 2021, 406, 1803–1817. [CrossRef] [PubMed]
- Perez-Miranda, M.; Tyberg, A.; Poletto, D.; Toscano, E.; Gaidhane, M.; Desai, A.P.; Kumta, N.A.; Fayad, L.; Nieto, J.; Barthet, M.; et al. EUS-guided Gastrojejunostomy Versus Laparoscopic Gastrojejunostomy: An International Collaborative Study. *J. Clin. Gastroenterol.* 2017, *51*, 896–899. [CrossRef]
- 66. Lai, C.H.; Lau, W.Y. Gallbladder cancer-a comprehensive review. Surgeon 2008, 6, 101-110. [CrossRef]
- 67. Batra, Y.; Pal, S.; Dutta, U.; Desai, P.; Garg, P.K.; Makharia, G.; Ahuja, V.; Pande, G.K.; Sahni, P.; Chattopadhyay, T.K.; et al. Gallbladder cancer in India: A dismal picture. *J. Gastroenterol. Hepatol.* **2005**, *20*, 309–314. [CrossRef]
- Caraceni, A.; Hanks, G.; Kaasa, S.; Bennett, M.I.; Brunelli, C.; Cherny, N.; Dale, O.; De Conno, F.; Fallon, M.; Hanna, M.; et al. Use of opioid analgesics in the treatment of cancer pain: Evidence-based recommendations from the EAPC. *Lancet Oncol.* 2012, 13, e58–e68. [CrossRef]
- 69. Benyamin, R.; Trescot, A.M.; Datta, S.; Buenaventura, R.; Adlaka, R.; Sehgal, N.; Glaser, S.E.; Vallejo, R. Opioid complications and side effects. *Pain Physician*. **2008**, *11* (Suppl. S2), S105–S120. [CrossRef]
- 70. Hamada, H. Interventional Management of Chronic Visceral Pain Syndromes. Anesth. Analg. 2021, 10, 77–84. [CrossRef]
- Loukas, M.; Klaassen, Z.; Merbs, W.; Tubbs, R.S.; Gielecki, J.; Zurada, A. A review of the thoracic splanchnic nerves and celiac ganglia. *Clin. Anat.* 2010, 23, 512–522. [CrossRef] [PubMed]

- 72. Puli, S.R.; Reddy, J.B.K.; Bechtold, M.L.; Antillon, M.R.; Brugge, W.R. EUS-guided celiac plexus neurolysis for pain due to chronic pancreatitis or pancreatic cancer pain: A meta-analysis and systematic review. *Dig. Dis. Sci.* 2009, *54*, 2330–2337. [CrossRef]
- Bang, J.Y.; Sutton, B.; Hawes, R.H.; Varadarajulu, S. EUS-guided celiac ganglion radiofrequency ablation versus celiac plexus neurolysis for palliation of pain in pancreatic cancer: A randomized controlled trial (with videos). *Gastrointest. Endosc.* 2019, *89*, 58–66.e3. [CrossRef] [PubMed]
- Kaufman, M.; Singh, G.; Das, S.; Concha-Parra, R.; Erber, J.; Micames, C.; Gress, F. Efficacy of endoscopic ultrasound-guided celiac plexus block and celiac plexus neurolysis for managing abdominal pain associated with chronic pancreatitis and pancreatic cancer. J. Clin. Gastroenterol. 2010, 44, 127–134. [CrossRef] [PubMed]
- Wyse, J.M.; Carone, M.; Paquin, S.C.; Usatii, M.; Sahai, A.V. Randomized, double-blind, controlled trial of early endoscopic ultrasound-guided celiac plexus neurolysis to prevent pain progression in patients with newly diagnosed, painful, inoperable pancreatic cancer. J. Clin. Oncol. 2011, 29, 3541–3546. [CrossRef]
- Feisthammel, J.; Mössner, J.; Hoffmeister, A. Palliative Endoscopic Treatment Options in Malignancies of the Biliopancreatic System. *Viszeralmedizin* 2014, 30, 238–243. [CrossRef]
- 77. Larghi, A.; Rimbaş, M.; Tringali, A.; Boškoski, I.; Rizzatti, G.; Costamagna, G. Endoscopic radiofrequency biliary ablation treatment: A comprehensive review. *Dig. Endosc.* **2019**, *31*, 245–255. [CrossRef]
- Deufel, C.L.; Furutani, K.M.; Dahl, R.A.; Grams, M.P.; McLemore, L.B.; Hallemeier, C.L.; Neben-Wittich, M.; Martenson, J.A.; Haddock, M.G. Technique for the administration of high-dose-rate brachytherapy to the bile duct using a nasobiliary catheter. *Brachytherapy* 2018, 17, 718–725. [CrossRef]
- Guo, Y.; Chen, J.; Liu, Y.; Hu, Y.H.; Li, Z.S. Iodine-125 biliary stent for palliative treatment of locally advanced gallbladder cancer. Endoscopy 2010, 42 (Suppl. S2), E259–E260. [CrossRef]
- 80. Clavien, P.A.; Awad, M.M.; Choti, M.A. Radiofrequency ablation of liver tumors. In *Atlas of Upper Gastrointestinal and Hepato-Pancreato-Biliary Surgery*; Springer: Berlin/Heidelberg, Germany, 2007.
- Steel, A.W.; Postgate, A.J.; Khorsandi, S.; Nicholls, J.; Jiao, L.; Vlavianos, P.; Habib, N.; Westaby, D. Endoscopically applied radiofrequency ablation appears to be safe in the treatment of malignant biliary obstruction. *Gastrointest. Endosc.* 2011, 73, 149–153. [CrossRef]
- Lee, Y.N.; Jeong, S.; Choi, H.J.; Cho, J.H.; Cheon, Y.K.; Park, S.W.; Kim, Y.S.; Lee, D.H.; Moon, J.H. The safety of newly developed automatic temperature-controlled endobiliary radiofrequency ablation system for malignant biliary strictures: A prospective multicenter study. J. Gastroenterol. Hepatol. 2019, 34, 1454–1459. [CrossRef] [PubMed]
- 83. Chen, Y.; Wang, X.L.; Yan, Z.P.; Wang, J.H.; Cheng, J.M.; Gong, G.Q.; Luo, J.J. The use of ¹²⁵I seed strands for intraluminal brachytherapy of malignant obstructive jaundice. *Cancer Biother. Radiopharm.* **2012**, *27*, 317–323. [CrossRef] [PubMed]
- Xu, X.; Li, J.; Wu, J.; Zhu, R.; Ji, W. A Systematic Review and Meta-analysis of Intraluminal Brachytherapy Versus Stent Alone in the Treatment of Malignant Obstructive Jaundice. *Cardiovasc. Intervent. Radiol.* 2018, 41, 206–217. [CrossRef] [PubMed]
- 85. Salgado, S.M.; Gaidhane, M.; Kahaleh, M. Endoscopic palliation of malignant biliary strictures. *World J. Gastrointest. Oncol.* 2016, *8*, 240–247. [CrossRef]
- Dumoulin, F.L.; Gerhardt, T.; Fuchs, S.; Scheurlen, C.; Neubrand, M.; Layer, G.; Sauerbruch, T. Phase II study of photodynamic therapy and metal stent as palliative treatment for nonresectable hilar cholangiocarcinoma. *Gastrointest. Endosc.* 2003, 57, 860–867. [CrossRef]
- Leggett, C.L.; Gorospe, E.C.; Murad, M.H.; Montori, V.M.; Baron, T.H.; Wang, K.K. Photodynamic therapy for unresectable cholangiocarcinoma: A comparative effectiveness systematic review and meta-analyses. *Photodiagnosis Photodyn. Ther.* 2012, 9, 189–195. [CrossRef]