Endoscopic full-thickness resection is a safe and effective method for the treatment of sigmoid schwannomas

OPEN
ACCESS

We report the case of a 49-year-old man with a distal sigmoid schwannoma that was accidentally found during a screening colonoscopy. The patient was referred to our Center for further evaluation. Endoscopic ultrasound (EUS) confirmed the presence of a sigmoid lesion showing a well-circumscribed hyperenhancing mass of 10 mm in diameter, compatible with a gastrointestinal stromal tumor. We decided to perform a full-thickness resection (FTR) of the lesion (► **Video 1**). Chromoendoscopy showed the submucosal lesion located in the distal sigmoid colon, near to a previously placed endoscopic tattoo (► **Fig. 1 a**). First, the edges of the lesion were marked with the FTR device (FTRD) Marking Probe (Olympus) (► **Fig. 1 b**), the lesion was pulled into the FTRD system set (Ovesco Endoscopy) (► **Fig. 1 c**) and then removed, with placement of an over-the-scope (OTS) clip (► **Fig. 1 d**). The resected lesion was recovered outside and placed on a cork for histological analysis (► **Fig. 2**). No peri-procedural complications were observed. Later the same day, after an adequate period of observation, the patient was discharged from our hospital in good general condition. At 3- and 6-month follow-up, rectosigmoidoscopy showed a flat and regular scar, with no macroscopic signs of residual tissue or recurrence, confirming the complete resection of the lesion.

Schwannomas are benign, encapsulated, slow-growing, and usually solitary tumors originating from Schwann cells of the peripheral nerve sheath [1]. In the literature, only two papers have been published on the treatment of schwannomas with FTR [2, 3]. Our experience confirms that FTR, performed by experienced endoscopists, represents a safe and curative technique for the treatment of this rare neoplasm of the gastrointestinal tract. In



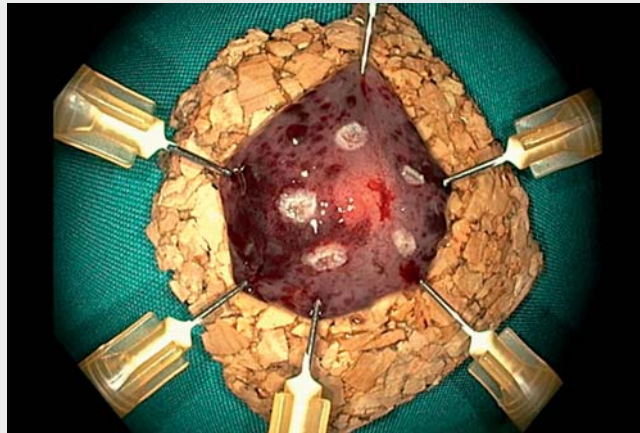

► **Video 1** Full-thickness resection of a distal sigmoid colon schwannoma.



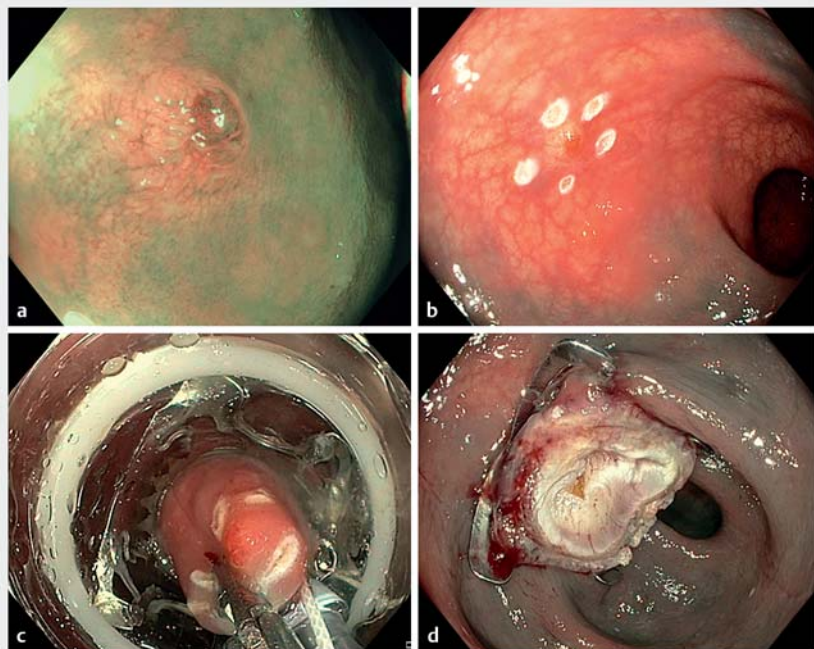

► **Fig. 1** Endoscopic images showing: **a** schwannoma of the sigmoid colon; **b** edges of the lesion marked with the full-thickness resection device (FTRD) Marking Probe (Olympus); **c** lesion pulled into the FTRD System Set (Ovesco Endoscopy); **d** over-the-scope (OTS) clip placed after resection of the schwannoma.



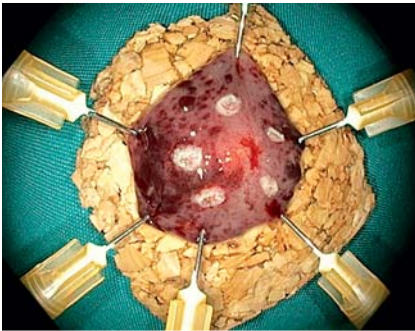

► **Fig. 2** Macroscopic appearance of the resected schwannoma pinned onto cork prior to histological analysis.

the future, prospective studies with a larger number of patients are needed for further validation of this technique in the treatment of schwannomas.

Endoscopy_UCTN_Code_CCL_1AD_2AC

Competing interests

The authors declare that they have no conflict of interest.

The authors

Martina De Siena¹, **Federico Barbaro**¹, **Luigi Giovanni Papparella**¹, **Cristina Ciuffini**¹, **Ivo Boškoski**^{1,2}

- 1 Digestive Endoscopy Unit, Fondazione Policlinico Universitario Agostino Gemelli-IRCCS, Rome, Italy
- 2 Centre for Endoscopic Research Therapeutics and Training, Università Cattolica S. Cuore, Rome, Italy

Corresponding author

Martina De Siena, MD

Fondazione Policlinico Universitario Agostino Gemelli IRCCS – Digestive Endoscopy Unit, Via della Pineta Sacchetti, 217, Roma, Lazio 00168, Italy
martina.desiena@unicatt.it

References

- [1] Bohlok A, El Khoury M, Bormans A et al. Schwannoma of the colon and rectum: a systematic literature review. *World J Surg Onc* 2018; 16: 125
- [2] Ferreira Cardoso M, Cai M, Xu M. Endoscopic full-thickness resection of a colonic schwannoma. *Dig Endosc* 2019; 31: e52–e53
- [3] Ming-yan C, Yun-shi Z, Ping-hong Z et al. Feasibility of endoscopic full-thickness resection in the treatment of colorectal submucosal tumors. *Zhonghua Wei Chang Wai Ke Za Zhi* 2012; 15: 679–681

Bibliography

Endoscopy 2023; 55: E278–E279

DOI 10.1055/a-1974-8646

ISSN 0013-726X

published online 2.12.2022

© 2022. The Author(s).

This is an open access article published by Thieme under the terms of the Creative Commons Attribution-NonDerivative-NonCommercial License, permitting copying and reproduction so long as the original work is given appropriate credit. Contents may not be used for commercial purposes, or adapted, remixed, transformed or built upon. (<https://creativecommons.org/licenses/by-nc-nd/4.0/>)

Georg Thieme Verlag KG, Rüdigerstraße 14, 70469 Stuttgart, Germany



ENDOSCOPY E-VIDEOS

<https://eref.thieme.de/e-videos>



Endoscopy E-Videos is an open access online section, reporting on interesting cases and new techniques in gastroenterological endoscopy. All papers include a high quality video and all contributions are freely accessible online. Processing charges apply (currently EUR 375), discounts and waivers acc. to HINARI are available.

This section has its own submission website at <https://mc.manuscriptcentral.com/e-videos>